

# HydroTherapy

## Case studies

### Case 4: Patient, female, 85 years old

**Description of wound:** Abrasion on left-arm elbow, at the beginning approx. 1.7 cm long wound; increased to 4 cm; previous treatment with Urgo Tüll



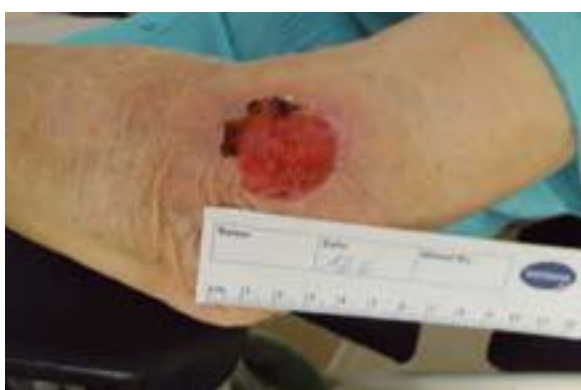

1. 13.06.14  
Start HydroTherapy: treatment with HydroClean® plus, 4 cm, round



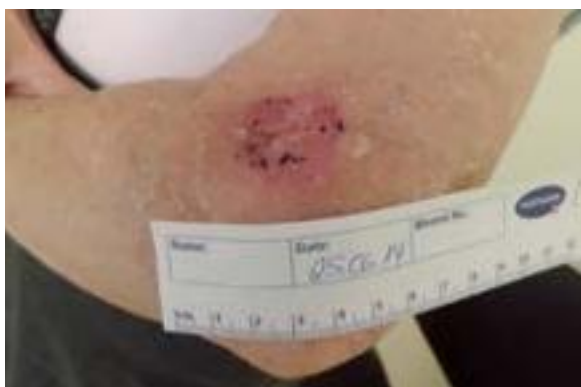

2. 19.06.14  
Until then, only one change of dressing HydroClean® plus; change to HydroTac® 8×8 cm

3. 25.06.14  
Complete wound closure, before reaching this point only one change of dressing HydroTac® required

(07/14) 086 256/7