

HydroTherapy

Case studies

Case 3: Patient, male, 82 years old

Description of wound: Post-operative wounds after cholecystectomy, 14-day treatment with Alginat and Urgo Start, no improvement of wound situation



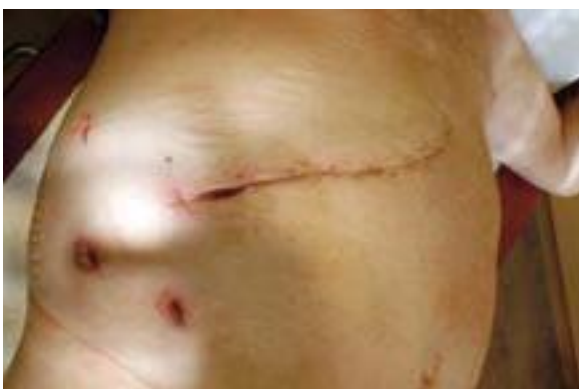

1. 21.05.14
Start HydroTherapy: three wounds with HydroClean® plus, 4 cm, round: more wounds treated with HydroClean® plus 5.5 cm round



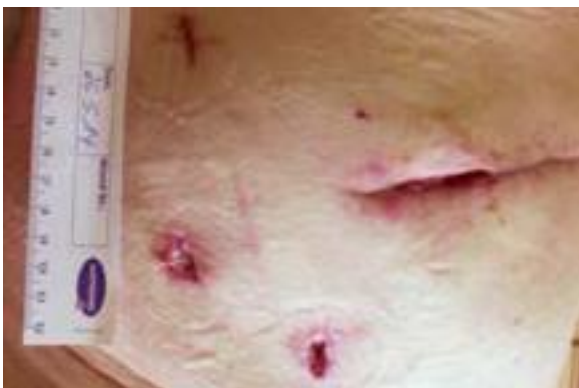

2. 26.05.14
Complete healing of one wound: continuation of treatment with HydroClean® plus

3. 02.06.14
Switchover to HydroTac®



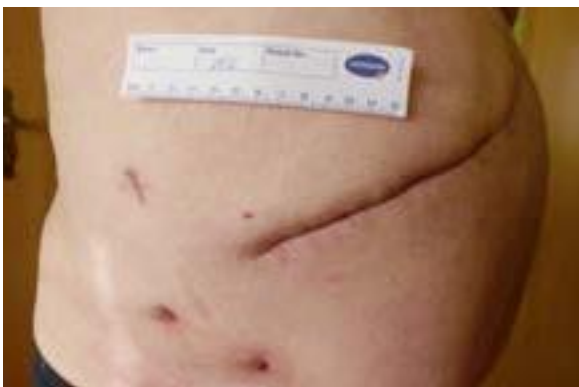

4. 18.06.14
Wound completely healed

(07/14) 086 256/7

